Journal of Chemical and Pharmaceutical Research, 2016, 8(4):901-905



Review Article

ISSN: 0975-7384 CODEN(USA): JCPRC5

Dens invagination: A review of literature and report of two cases

Shardha Bai Rathod^{1*}, S. Padmashree² and Anand V. Nimbale¹

¹Department of Dentistry: Shri B. M. Patil Medical College and Research Centre ²Department of Oral Medicine and Radiology Vydehi Dental College Bangalore Vijayapur - 586103, Karnataka, India

ABSTRACT

Dens invaginatus is a malformation of teeth resulted during development with infolding of dental papilla. The affected teeth radiographically show an in folding of enamel and dentin which may extend in to pulp cavity, root and root apex. Root canal treatment of these teeth is difficult due to complex root anatomy. As such, early identification of a tooth affected by dens invaginatus is important. The aim of the present report is to review the prevalence, aetiology and classification of the anomaly; with two case reports highlight the clinical and radiographic features together with management options.

Key words: Dens in dente, invaginated odontome, tooth inclusion, dentoid in dente.

INTRODUCTION

Dens invaginatus or 'dens in dente' is a developmental malformation of the tooth resulting from infolding of the dental papilla before calcification. The affected teeth radiographically show an infolding of enamel and dentine which may extend deep into the pulp cavity and into the root and sometimes even reach the root apex¹. Dens invaginatus in a human tooth was first described by a dentist named Socrates in 1856 (Schulze 1970)². Muhlreiter reported on anomalous cavities in human teeth in the year (1873)³. In the year 1887 Tomes reported` The enamel investing the crown may be, and often is, perfectly well-developed; but we shall find at some point a slight depression, in the centre of which is a small dark spot⁴. In 1897 Busch first suggested the use of 'dens in dente' which implies the radiographic appearance of a tooth within a tooth. However, Hunter (1951)⁵ suggested the term 'dilated composite odontome' which infers an abnormal dilatation of the dental papilla whilst Colby (1956)⁶ recommended the use of 'gestant anomaly'. Dens invaginatus is common clinical finding in permanent teeth and probably occurs more often than other developmental anomalies. For example, Backman & Wahlin (2001)⁷ examined a group of 739 individuals and reported that 6.8% of subjects had evidence of dens invaginatus.

Prevalence of dens invaginatus:

The prevalence of maxillary lateral incisors and bilateral occurrence is not uncommon and occurs in 43% of all cases (Granhnen et al.1959)⁸. Conklin 1968 presented a patient with all maxillary central and lateral incisors affected 9 .

The permanent maxillary lateral incisor appears to be the most frequently affected tooth (Hulsmann 1997)¹ with posterior teeth less likely to be affected (Conklin 1978, Lee et al.1988)¹⁰⁻¹¹. Of the affected teeth, 90% were lateral incisors and only 6.5% were posterior teeth; interestingly, no mandibular teeth were reported to be affected by dens invaginatus. Krolls $(1969)^{12}$ detected dental invaginations in maxillary central incisors as well as in several maxillary and mandibular bicuspids in one patient. Conklin $(1978)^{10}$ found the anomaly in four mandibular incisors in one patient. There have also been case reports of dens invaginatus occurring in the primary dentition (Rabinowitch 1952, Holan 1998, Kupietzky 2000, Eden et al. 2002). Interestingly, Mann et al. $(1990)^{13}$ in a study of skeletons identified the anomaly in the deciduous second molar of a 5-year-old fourteenth-century.

Actiology of dens invaginatus :

The aetiology of dens invaginatus malformation is controversial and remains unclear. Over the last decades several theories have been proposed to explain the aetiology of dental invaginations:

• Kronfeld $(1934)^{14}$ considered that the problem was the result of the retardation of a focal group of cells, with those surrounding continuing to proliferate normally and engulfs the static area.

• Rushton $(1937)^{15}$ proposed that the invagination is a result of rapid and aggressive proliferation of a part of the internal enamel epithelium invading the dental papilla.

• Atkinson $(1943)^{16}$ suggested that the problem was the result of external forces exerting an effect on the tooth germ during development. Such forces could be from adjacent tooth germs results in buckling of the enamel organ.

• Whilst other external factors such as trauma (Gustafson and Sundberg 1950)¹⁷ and infection (Fischer 1936, Sprawson 1937)¹⁸⁻¹⁹ have also been suggested as a cause.

• During the development of teeth ectomesenchymal signalling systems that occur between the dental papilla and the internal enamel epithelium affect tooth morphogenesis (Ohazama et al. 2004)²⁰.

• The absence of certain molecules for the normal growth can result in abnormally shaped teeth as well as defects in the developing tooth germ (Dassule et al. 2000)²¹. For the above reason the proposal that genetic factors may be the cause of dens invaginatus has some credibility (Grahnen et al. 1959).

• Ochlers (1957) $^{22-23}$ considered that distortion of the enamel organ during tooth development and subsequent protrusion of a part of the enamel organ will lead to the formation of an enamel-lined channel ending at the cingulum or occasionally at the incisal tip. The latter might be associated with irregular crown form.

Classification of dens invaginatus:

The first attempt to classify dens invaginatus was by Hallet (1953)²⁴ suggested the existence of four types of invagination based on both clinical and radiographic criteria. Schulze & Brand (1972)²⁵ suggested an assessment based on twelve possible variations in clinical and radiographic appearance of the invagination.

However, the most commonly used classification described by Oehlers $(1957)^{22}$ because of its simple nomenclature and ease of application. This system categorizes invaginations into three classes as determined by how far they extend radiographically from the crown into the root (figure 1).

Type I (A): An enamel-lined minor form occurring within the confines of the crown not extending beyond the amelocemental junction.

Type II (B&C): An enamel-lined form which invades the root but remains confined as a blind sac. It may or may not communicate with the dental pulp.

Type III (D): a form which penetrates through the root perforating at the apical area showing a 'second foramen' in the apical or in the periodontal area. There is no immediate communication with the pulp. The invagination may be completely lined by enamel, but frequently cementum will be found lining the invagination.

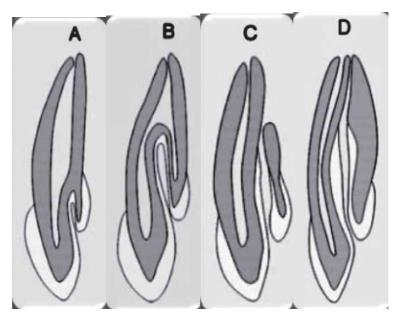

Figure No.1 showing Dens invaginatus: Type I (A) Dens invaginatus: Type II(B) Dens invaginatus: Type II(C) Dens invaginatus: Type III (D)

CASE REPORT: 1

■A 12-year old male patient was referred to the department of dentistry in VID &RC for dental treatment of the maxillary left lateral incisor. On examination patient could not give a definite history of trauma, but complaints of swelling and pus discharge intermittently in relation to maxillary left lateral incisor since one month. A slight tender swelling was noted on palpation in the vestibule of the apex of the tooth with 21, 22 and sinus opening present. Vitality Testing= 21, 22(No response on thermal testing). A periapical radiograph revealed a diffuse apical radiolucency with abnormal crown and root canal morphology. The radiopaque infolding of enamel in the coronal aspect with a opening in the incisal edge extending in the pulp chamber & radicular canal with an open apex surrounded by well defined radiolucency extended periapically involving 21, 22. Diagnosis was made as Dens Invaginatus type II with 22, with necrotic pulp and a periapical abscess. Hence endodontic treatment was recommended with 21, 22.

■ A 25 year old male patient reported to department of dental in VID & RC with the chief complaint of discolouration of the tooth of the maxillary right central incisor. No previous history of trauma. History of pain and swelling had been present intermittently for last 3 months. On examination morphologically tooth was large in size, discoloured, rotated and extruded. On palpation tender on percussion is noticed with grade I mobility. Periapical radiograph revealed the presence of a dens invaginatus type II with 11, with a abnormal root morphologically and open apex in tooth associated with a large periapical radiolucency. Vitality Testing= 11(No response on thermal testing). Diagnosis was made as Dens Invaginatus type II with 11 necrotic pulp and a periapical abscess. Hence endodontic treatment was recommended with 11 followed by apicocurrettage and retrofilling.

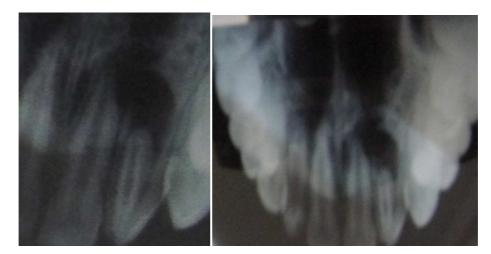

Figure 2 - Pre operative IOPAR (intra oral periapical radiograph & occlusal radiograph)

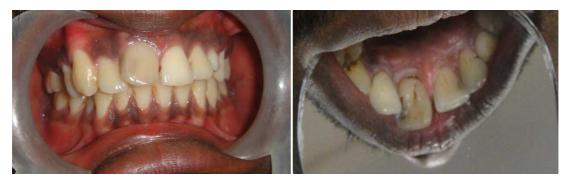

Figure 3 - Clinical appearance of right maxillary central incisor and with a palatal pit

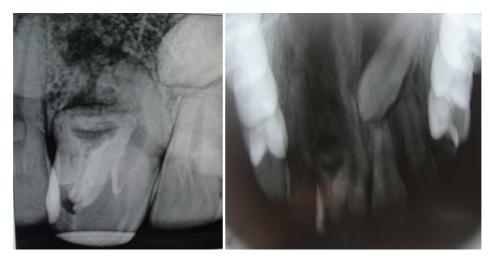

Figure 4- Pre operative IOPAR (intra oral periapical radiograph & occlusal radiograph)

DISCUSSION

Dens in dente may occur in any anterior teeth but is most commonly observed in maxillary lateral incisor. Such invaginations cause widening of the pulp chamber and predispose the tooth to decay because of its anatomic malformation of crown, root, with open apex.

Because of the presence of an unpredictable internal anatomy of invaginated teeth makes their treatment difficult particularly of type II and III¹. A complete disinfection of the canal is to promote healing of affected periradicular tissues. In this sodium hypochlorite as irrigation and calcium hydroxide as intracanal medication between appointments were used to obtain this result²⁶. Many dentists preferred extraction of such cases when an extensive mobility and radicular lesion was present. The awareness among the patients to retain the teeth and for modern equipments and techniques for endodontic therapy has initiated an attempt to treat such cases more successfully. Ingle has expressed his opinion that most of these teeth can be successfully treated endodontically including retrofilling²⁷. In endodontic therapy teeth with pulp necrosis and open apex it is difficult to obtaining an adequate closure of the root canal. The clinical procedure required for these teeth is based on the principle of pulp space disinfection allowing the formation of a mineralized tissue barrier at the apex of the tooth calcium hydroxide is the most commonly used medication for this purpose²⁸. MTA has been proposed as a material for immediate closure of the apical opening without waiting for a natural healing process.

CONCLUSION

The exact aetiology of dens invaginatus is unknown although a genetic cause is probably the most likely factor of cause, further investigation is needed. Most of the case the treatment is limited to extraction, because of complex tooth anatomy. Hence routine dental check-up and radiograph follow up is needed for better endodontic treatment and prognosis.

REFERENCES

[1] Hulsmann M (**1997**) International Endodontic Journal 30, 79–90.

[2] Schulze C (**1970**) Developmental abnormalities of the teeth and the jaws. In: orlin O, Goldman H, eds. Thoma's Oral Pathology. pp. 96–183, St. Louis, USA: Mosby.

- [3] Muhlreiter E (1873) Deutsche Vierteljahresschrift für Zahnheilkunde 13, 367–72.
- [4] Tomes J (1887) A System of Dental Surgery, 3rd edn. pp. 652–5. London, UK: J. & A. Churchill.
- [5] Hunter HA (1951). Oral Surgery, Oral Medicine, and Oral Pathology 4, 668–73.
- [6] Colby RA (1956) Colour Atlas of Oral Pathology. Philadelphia: J.B. Lipincott Co., pp. 34–5.
- [7] Backman B, Wahlin YB (2001) International Journal of Paediatric Dentistry 11, 11–7.
- [8] Grehnen H, Lindahal B, Omnell K (1959) Odontologisk Revy 10, 115–37.
- [9] Conklin WW (**1968**) Oral Surgery, Oral Medicine and Oral Pathology 25, 193.
- [10] Conklin WW (**1975**) Oral Surgery, Oral Medicine and Oral Pathology 39, 949–52.
- [11] Lee AM, Bedi R, O'Donnell D (1988) Australian Dental Journal 33, 310–2.
- [12] Krolls SO (1969) Oral Surgery, Oral Medicine and Oral Pathology 27, 648.
- [13] Mann RW, Dahlberg AA, Stewart TD (1990) Oral Surgery, Oral Medicine, and Oral Pathology 70, 90-4.

[14] Kronfeld R (1934) Journal of Dental Research 14, 49-66.

[15] Rushton MA (1937) British Dental Journal 63, 65-85.

[16] AtkinsonSR (1943) American Journal of Orthodontics 29, 685–98.

[17] Gustafson G, Sundberg S (1950). British Dental Journal 88, 83–8, 111–122, 144–6.

[18] Fischer CH (1936) Deutsche Zahn-, Mund-, und Kieferheilkunde 3, 621–34.

[19] Sprawson EC (1937) Odontomes. British Dental Journal 62, 177–201.

[20] Ohazama A, Courtney JM, Sharpe PT (2004) Opg Journal of Dental Research 83, 241-4.

[21] Dassule HR, Lewis P, Bei M, Maas R, McMahon AP. (2000) Development 127, 4775–85.

[22] Oehlers FA (1957a) Oral Surgery, Oral Medicine, and Oral Pathology 10, 1204–18.

[23] Oehlers FA (1957b) Oral Surgery, Oral Medicine and Oral Pathology 10, 1302–16.

[24] Hallet GE (1953) Proceedings of the Royal Society of Medicine 46, 491–9.

[25] Schulze C, Brand E (**1972**) Zahnarztliche Welt, zahnarztliche Reform, ZWR 81, 569–73, 613–20, 653–60, 699–703.

[26] Hasselgren G, Olsson B, Check M. J Endod 1988; 14:125-7.

[27] Ingle JI, Richard W, Malammed S, Coil J, Bahccal J. Preparation for endodontic Treatment. In: Ingle JI, Bakland LK eds. Endodontics, ed 5, Philadelphia: B.C.Decker; **1994**: 362.

[28] Giuliani V, Baccetti T, Pace R, Pagavino G. Dent Traumatol 2002; 18:217-21.